LUNG CANCER SCREENING AND COPD

Mary Salvatore MD, MBA

A series of several parallel white lines of varying lengths and positions, all slanted diagonally from the bottom-left towards the top-right, located on the right side of the slide.





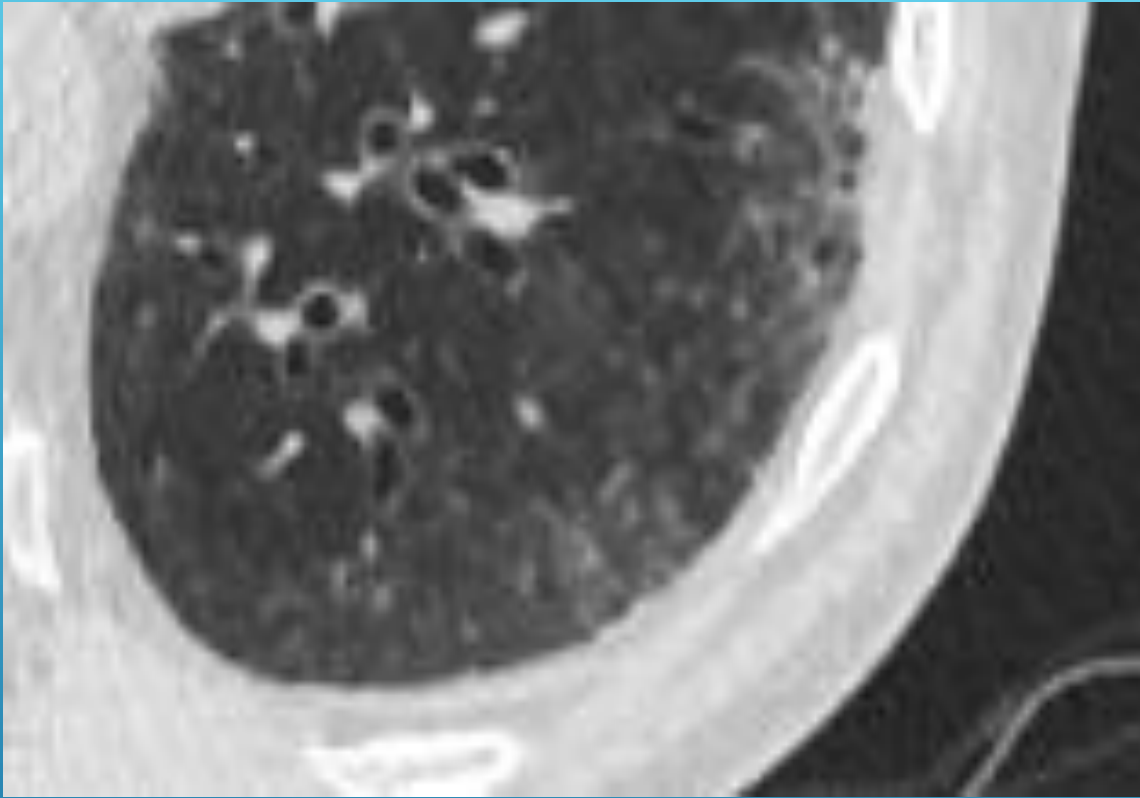

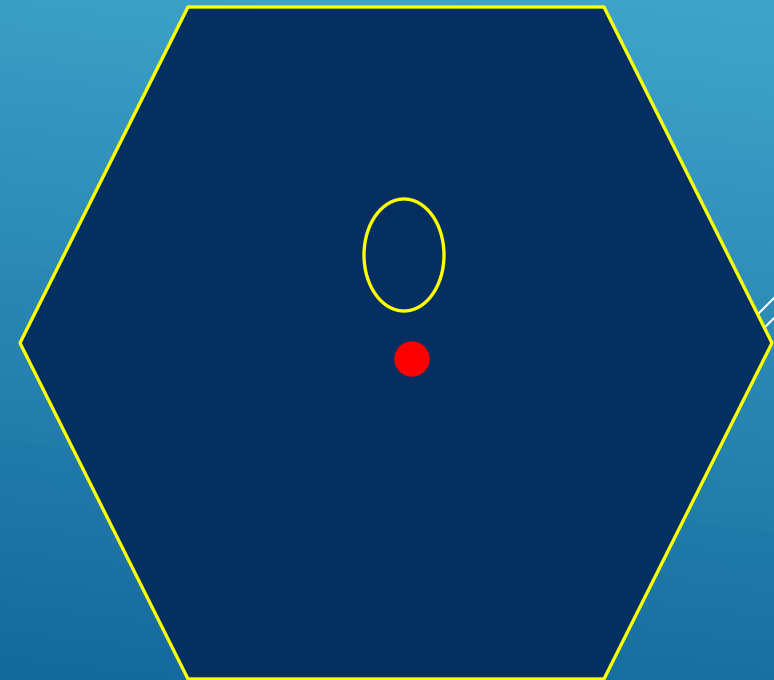

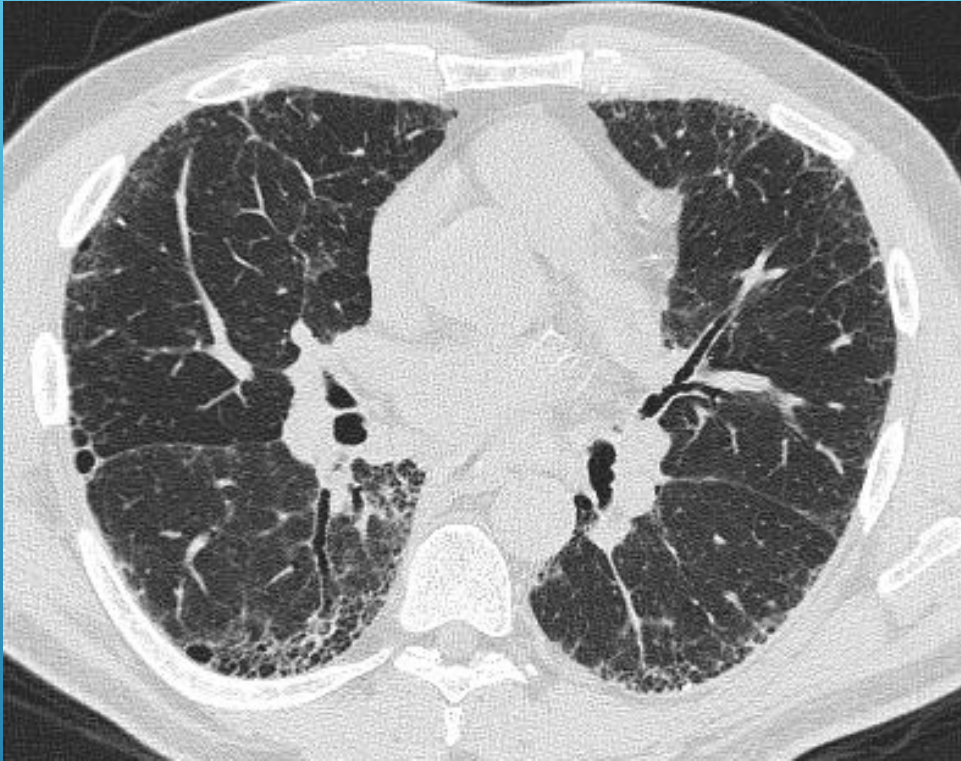

- ▶ **S**ubpleural basilar predominant fibrosis
- ▶ **R**eticulations
- ▶ **H**oneycombing
- ▶ **A**bsence of features that would suggest an alternative diagnosis

ATS GUIDELINES FOR UIP



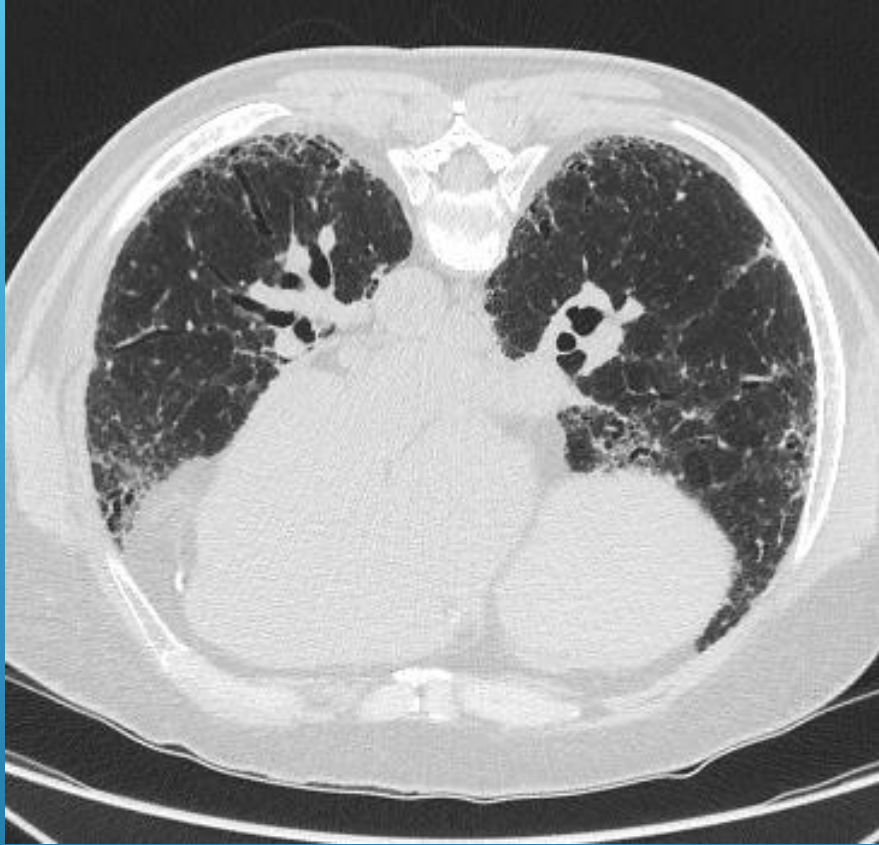

- ▶ **S**ubpleural basilar predominant fibrosis
- ▶ **R**eticulations
- ▶ **H**oneycombing
- ▶ **A**bsence of features that would suggest an alternative diagnosis

ATS GUIDELINES FOR PROBABLE UIP

